

## SMALL AMALGAM

This amalgam filling was placed ten years previously. There was the possibility of leakage.



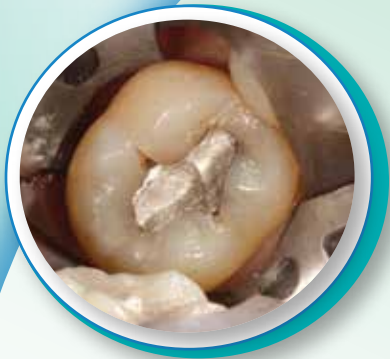

When the amalgam filling was removed there was indeed **decay**.



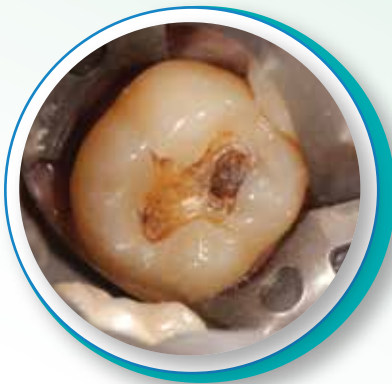

A composite resin filling material was used to restore the tooth back to its normal condition.



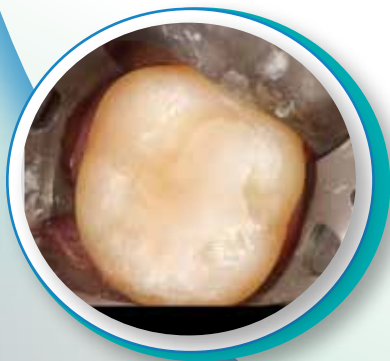

## TOOTH FRACTURE

This tooth had an amalgam filling that fell out. It is now fractured. The expansion and contraction of the amalgam contributed to this fracture.



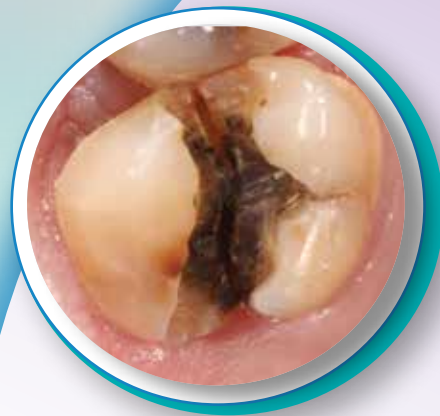

This tooth has a fracture that is very severe. The broken fragment will have to be removed and evaluated.



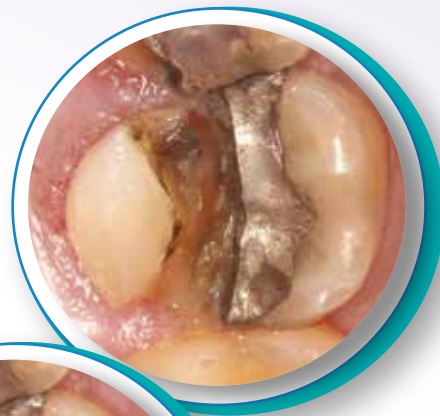

After the broken fragment was removed it was clear that the tooth had to be **extracted**.



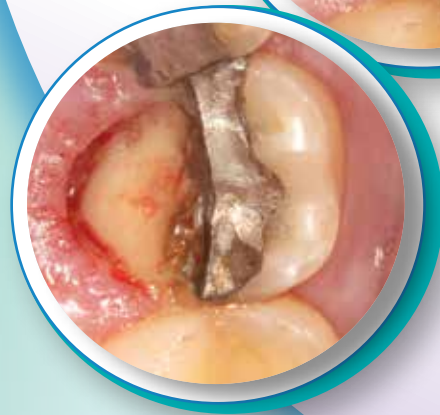

## OLD FILLINGS

These old amalgam fillings were leaking, yet they had no symptoms to indicate a problem.



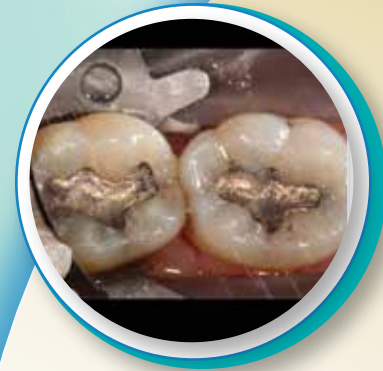

The amalgam fillings were removed. There was decay under the fillings that was caused by the leakage of the dental amalgam.



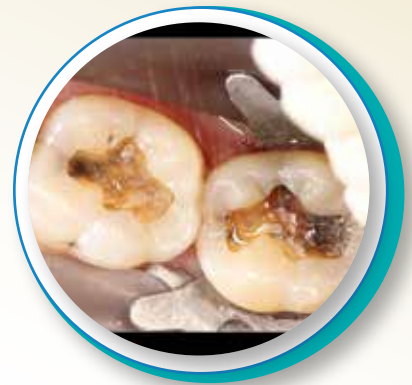

The teeth were filled using a modern composite resin filling material.

